



Reverse Phenotyping in Patients with Skin Capillary Malformations and Mosaic GNAQ or GNA11 Mutations Defines a Clinical Spectrum with Genotype-Phenotype Correlation

Maud Jordan, Virginie Carmignac, Arthur Sorlin, Paul Kuentz, Juliette Albuissou, Luca Borradori, Emmanuelle Bourrat, Odile Boute, Nenad Bukvic, Anne-Claire Bursztejn, et al.

► To cite this version:

Maud Jordan, Virginie Carmignac, Arthur Sorlin, Paul Kuentz, Juliette Albuissou, et al.. Reverse Phenotyping in Patients with Skin Capillary Malformations and Mosaic GNAQ or GNA11 Mutations Defines a Clinical Spectrum with Genotype-Phenotype Correlation. Journal of Investigative Dermatology, 2019, 10.1016/j.jid.2019.08.455 . hal-03158801

HAL Id: hal-03158801

<https://hal.science/hal-03158801>

Submitted on 20 May 2022

HAL is a multi-disciplinary open access archive for the deposit and dissemination of scientific research documents, whether they are published or not. The documents may come from teaching and research institutions in France or abroad, or from public or private research centers.

L'archive ouverte pluridisciplinaire **HAL**, est destinée au dépôt et à la diffusion de documents scientifiques de niveau recherche, publiés ou non, émanant des établissements d'enseignement et de recherche français ou étrangers, des laboratoires publics ou privés.



Distributed under a Creative Commons Attribution - NonCommercial 4.0 International License

Letter

Reverse phenotyping in patients with skin capillary malformations and mosaic *GNAQ* or *GNA11* mutations defines a clinical spectrum with genotype-phenotype correlation.

Maud Jordan ^{1*}, Virginie Carmignac^{2,3*}, Arthur Sorlin², Paul Kuentz², Juliette Albuissou⁴, Luca Borradori⁵, Emmanuelle Bourrat⁶, Odile Boute⁷, Nenad Bukvic⁸, Anne-Claire Bursztejn⁹, Christine Chiaverini¹⁰, Bruno Delobel ¹¹, Marine Fournet¹², Jehanne Martel³, Alice Goldenberg¹³, Smaïl Hadj-Rabia¹⁴, Antoine Mahé¹⁵, Annabel Maruani¹⁶, Juliette Mazereeuw¹⁷, Cyril Mignot¹⁸, Fanny Morice-Picard¹⁹, Marie-Laure Moutard²⁰, Florence Petit⁷, Justine Pasteur¹, Alice Phan²¹, Sandra Whalen¹⁸, Marjolaine Willems²², Christophe Philippe², Pierre Vabres^{1,2,3}

¹Service de dermatologie, CHU Dijon Bourgogne, Dijon, France;

²Equipe INSERM UMR1231, Génétique des Anomalies du développement, Université Bourgogne Franche-Comté, Dijon, France;

³Centre de référence MAGEC-Mosaïque CHU de Dijon, Dijon, France.

⁴Service de génétique médicale, HEGP Hôpital Européen Georges Pompidou, Paris, France;

⁵Service de dermatologie, Berne, Suisse;

⁶Service de dermatologie, CHU Paris-GH St-Louis Lariboisière, Paris, France;

⁷Clinique de Génétique "Guy Fontaine" - Centre de référence CLAD, CHRU de Lille, Lille, France;

⁸Service de génétique, Bari, Italy;

⁹Service de dermatologie, CHRU de Nancy, Vandœuvre-lès-Nancy, France;

¹⁰Service de dermatologie, CHU de Nice, Nice, France;

¹¹Service de génétique médicale et cytogénétique, GH de l'Institut Catholique de Lille, Lille, France ;

¹²Service de dermatologie, CHU de Bordeaux, Bordeaux, France;

¹³Service de génétique, CHU de Rouen, Rouen, France;

¹⁴Reference Centre for Genodermatoses and Rare Skin Diseases (MAGEC) and Department of Dermatology, Hopital Universitaire Necker-Enfants Malades, APHP, Paris, France; Université de Paris (Descartes), Institut Imagine, Paris, France¹⁵Service de dermatologie, CH de Colmar, Colmar, France;

¹⁶Service de dermatologie, CHRU Trousseau – Chambray, Tours, France;

¹⁷Service de dermatologie, CHU de Toulouse, Toulouse, France;

¹⁸Service de Génétique clinique et Médicale, Hôpital Armand Trousseau- APHP , Paris, France;

¹⁹Service de génétique médicale, CHU de Bordeaux, Bordeaux, France ;

²⁰Service de Neuropédiatrie - Unité de neuropédiatrie et pathologie du développement, CHU Paris Est - Hôpital d'Enfants Armand-Trousseau, Paris, France ;

²¹Service de Néphrologie Rhumatologie Dermatologie, HCL Groupement Hospitalier Est - Hôpital Femme Mère-Enfant, Bron, France ;

²²Service de génétique médicale, CHU de Montpellier, Montpellier, France.

* Authors contribute equally to this work

Corresponding author :

Virginie Carmignac, PhD
MAGEC-Mosaique reference center
INSERM UMR1231 - Equipe GAD
Bâtiment B3
15 boulevard Maréchal de Lattre de Tassigny
21070 Dijon Cedex
Phone : 0033380396659
Fax : 003380396600
Mail : virginie.carmignac@u-bourgogne.fr

Twitter handle : @GAD_Mosaic

To the Editor

Post-zygotic mutations in *GNAQ/GNA11* genes encoding heterotrimeric G protein alpha subunits account for skin mosaic conditions with vascular or pigmentary anomalies (Shirley et al. 2013; Thomas et al. 2016; Couto et al. 2017; Siegel et al. 2018). We sought to delineate the phenotype of 32 patients with skin capillary malformations (CMs) harbouring an activating post-zygotic mutation in *GNA11* or *GNAQ* in affected skin. Nevus flammeus, ipsilateral segmental overgrowth, varicose veins and macrocephaly were associated with *GNAQ* mutations, whereas cutis marmorata, nevus anemicus, and ipsilateral hypotrophy were associated with *GNA11* mutations. Pigmentary anomalies were only associated with pigment skin type. Additional extracutaneous features included ocular and neurological anomalies of the Sturge-Weber syndrome, varicose veins with deep vein thrombosis, and hypertension with renal anomalies, encompassing a wide clinical spectrum.

All 32 patients (19 females, 13 males) aged 3 months to 67 years (median 14 years) were referred for genetic testing because of cutaneous CMs suggesting involvement of *GNA11* or *GNAQ*, and were included in the *Mosaic Undiagnosed Skin Traits And Related Disorders* (M.U.S.T.A.R.D. - NCT01950975) cohort, approved by our regional institutional review board and ethics committee. Five patients with phakomatosis pigmentovascularis (PPV) were previously reported (Thomas et al. 2016). Written informed consent from all participants or their parents was obtained. Ultradeep next generation sequencing of the whole coding sequence of *GNAQ/GNA11* (600 X to 6700 X) was performed on DNA from affected skin and venous blood on a MiSeq (Illumina®) according to standard protocol.

Patients were phenotypically classified based on clinical charts and photographs from

referring clinicians, with additional data from a standardised questionnaire addressing vascular, pigmentary, neurological and ocular involvement, or overgrowth. Cutaneous CMs were subclassified as suggested by Happle: nevus flammeus (port wine stain), nevus roseus (pale pink nevus), cutis marmorata/reticulate CM, and nevus anemicus (Figure 1) (Happle 2015). Patients with vascular and pigmentary manifestations were diagnosed with PPV and classified into one of the three types defined by Happle (Happle 2005). Patients with vascular anomalies and segmental asymmetry (overgrowth or hypotrophy) were assigned to one of the six types defined by Oduber et al (Oduber et al. 2011). Association between phenotypes and *GNAQ* or *GNA11* mutations was analysed using two-tailed Fisher's exact test.

Most patients (n=19) carried a post zygotic p.Arg183Gln *GNAQ* mutation in their CMs, and only one had a p.Arg183Gly *GNAQ* mutation (Table 1 S1). Twelve patients carried a *GNA11* mutation: p.Arg183Cys (n=10), p.Arg183His (n=1), p.Gln209His (n=1). A post zygotic *PIK3CA* mutation was excluded in 9 patients – two initially referred for suspicion of macrocephaly – capillary malformation – polymicrogyria syndrome (MCAP, OMIM#602501), the seven others with a Klippel-Trénaunay syndrome (KTS). Variant allele fraction in affected tissue ranged from 1 % to 17 % (median = 5%).

Cutaneous CMs (Figure 2A) involved the face in 21 patients, and multiple body segments in 23. Nevus flammeus was associated with *GNAQ* rather than *GNA11* mutations, yet not significantly (p=0.069). In contrast, nevus anemicus and cutis marmorata were associated with *GNA11* mutations (p= 0.030 and p=0.042, respectively). Nevus roseus did not show any association with either *GNAQ* or *GNA11* mutations. Nevus anemicus was always associated with other CMs (resulting in nevus vascularis mixtus), mainly cutis marmorata (10 patients).

Pigmentary anomalies associated with CMs, (Figure 2B) consisted of extensive dermal melanocytosis, scleral melanocytosis, or café-au-lait macules, and led to a diagnosis of PPV in 11 patients. They were not preferentially associated with either *GNAQ* or *GNA11* mutations but instead with pigment skin types III-V (11/20 patients), and were absent in skin types I-II ($p=0.006$). Similar findings had previously been reported (Polubothu and Kinsler 2017). All PPV cesioflammea patients carried *GNAQ* mutations, whereas all PPV cesiomarmorata patients carried *GNA11* mutations. No patients had PPV spilorosea. Three PPV patients could not be classified.

In patients with facial CMs (Figure 2C), macrocephaly or hemifacial overgrowth were associated with a *GNAQ* mutation. Thirteen patients had Sturge-Weber syndrome, with seizures, brain MRI anomalies (leptomeningeal angiomatosis, cortical atrophy with calcifications), or glaucoma, without preferential *GNAQ* or *GNA11* genotype. In patients with extra-cephalic CMs (Figure 2D), proportionate ipsilateral segmental overgrowth was found in 50%, mainly with nevus flammeus-type CMs and *GNAQ* mutations. In contrast, all patients with ipsilateral segmental hypotrophy (inverse Klippel-Trénaunay syndrome)(Danarti et al. 2007) carried a *GNA11* mutation. Varicose veins were present in 7 patients with *GNAQ* mutations. Three of them experienced deep vein thrombosis. Most patients with overgrowth could be clinically classified as type 1 (CM type) or 2 (CM-venous malformation type), but types 3 (Klippel-Trénaunay type) and 6 (reticular CM type) were also found. Two patients could not be classified.

Six patients had arterial hypertension, associated with renal artery dysplasia in two, and renal hypoplasia in two. No preferential association with either *GNAQ* or *GNA11* mutations was found.

Our results suggest that clinical features in CM patients may differentiate between *GNAQ* and *GNA11* mutations, although more patients need to be studied to corroborate our findings. A limitation to our study is the absence of information on evolution. CMs may be classified differently at birth than later in life, particularly cutis marmorata/reticulate CM, which may evolve into a homogeneous CM with time. Likewise, with age, nevus roseus may darken and EDM may fade away. Also, extensive skin involvement in most patients and high frequency of extracutaneous manifestations reflect ascertainment bias, as only severe forms were referred. Yet, posterior phenotyping has allowed us to better define the highly variable mosaic *GNAQ/GNA11*-related clinical spectrum. Association of overgrowth with a slow flow vascular anomaly can be diagnosed as KTS (Vahidnezhad et al. 2016). However, *GNAQ/GNA11*-related overgrowth, previously reported (Couto et al. 2017), was proportionate and milder than in *PIK3CA*-related KTS (Keppler-Noreuil et al. 2014; Keppler-Noreuil et al. 2015). The term “diffuse capillary malformation with overgrowth” (DCMO) has been suggested for extensive reticular/homogeneous CMs with proportionate overgrowth (Lee et al. 2013), and may apply to many patients in our series. No correlation was found between *GNAQ/GNA11* mutations and the classification of vascular anomalies associated with deregulated growth by Oduber et al., since our patients belonged to four of the six subtypes, or could not be classified at all (Oduber et al. 2011). Varicose veins and thrombosis may be associated with overgrowth. To our knowledge, hypertension and renal anomalies had not previously been reported in association with *GNAQ/GNA11* mutations. They are reminiscent of the vascular manifestations of neurofibromatosis type I, due to mutations in a small G protein, and should be considered in the clinical assessment and follow-up of *GNAQ/GNA11* patients.

Data availability statement

No datasets were generated"

Conflict of interest statement

The authors have no conflict of interest to declare.

Acknowledgements

We thank subjects and their family involved in the study and the Centre de Calcul from Burgundy university (CCuB, [https:// haydn2005.u-bourgogne.fr/dsi-ccub/](https://haydn2005.u-bourgogne.fr/dsi-ccub/)) for technical support and management of the information technology platform. This work was funded by Société Française de Dermatologie, Conseil Régional de Bourgogne, Centre Hospitalier Universitaire Dijon-Bourgogne, Ministère des Affaires Sociales et de la Santé, Direction Générale de l'Offre de Soins (DGOS), through the Programme Hospitalier de Recherche Clinique (PHRC).

CRedit statement

PV defined goals of the project, supervised the work and acquired financial support. JA, LB, EB, OB, NB, ACB, CC, BD, MF, JM, AG, SH-R, AM, AM, JM, CM, FM-P, M-LM, FP, JP, AP, SW, MW, PV provided clinical details and samples. MJ collected data and wrote the original draft. MJ, VC, PV synthesized study data. VC, AS, PK, CP validated genetic results. VC and PV reviewed and edited the manuscript.

References

- Couto JA, Ayturk UM, Konczyk DJ, Goss JA, Huang AY, Hann S, et al. A somatic *GNA11* mutation is associated with extremity capillary malformation and overgrowth. *Angiogenesis*. 2017;20(3):303–6.
- Danarti R, König A, Bittar M, Happle R. Inverse Klippel-Trenaunay Syndrome: Review of Cases Showing Deficient Growth. *Dermatology*. 2007;214(2):130–2.
- Happle R. Phacomatosis pigmentovascularis revisited and reclassified. *Arch Dermatol*. 2005;141(3):385–8.
- Happle R. Capillary malformations: a classification using specific names for specific skin disorders. *J Eur Acad Dermatol Venereol JEADV*. 2015;29(12):2295–305.
- Keppler-Noreuil KM, Rios JJ, Parker VER, Semple RK, Lindhurst MJ, Sapp JC, et al. PIK3CA-Related Overgrowth Spectrum (PROS): Diagnostic and Testing Eligibility Criteria, Differential Diagnosis, and Evaluation. *Am J Med Genet A*. 2015;0(2):287–95.
- Keppler-Noreuil KM, Sapp JC, Lindhurst MJ, Parker VER, Blumhorst C, Darling T, et al. Clinical delineation and natural history of the *PIK3CA*-related overgrowth spectrum. *Am J Med Genet A*. 2014;164(7):1713–33.
- Lee MS, Liang MG, Mulliken JB. Diffuse capillary malformation with overgrowth: A clinical subtype of vascular anomalies with hypertrophy. *J Am Acad Dermatol*. 2013;69(4):589–94.
- Oduber CEU, van der Horst CMAM, Sillevius Smitt JH, Smeulders MJC, Mendiratta V, Harper JJ, et al. A proposal for classification of entities combining vascular malformations and deregulated growth. *Eur J Med Genet*. 2011;54(3):262–71.
- Polubothu S, Kinsler VA. The ethnic profile of patients with birthmarks reveals interaction of germline and postzygotic genetics. *Br J Dermatol*. 2017;176(5):1385–7.
- Shirley MD, Tang H, Gallione CJ, Baugher JD, Frelin LP, Cohen B, et al. Sturge–Weber Syndrome and Port-Wine Stains Caused by Somatic Mutation in *GNAQ*. *N Engl J Med*. 2013 May 23;368(21):1971–9.
- Siegel DH, Cottrell CE, Streicher JL, Schilter KF, Basel DG, Baselga E, et al. Analyzing the Genetic Spectrum of Vascular Anomalies with Overgrowth via Cancer Genomics. *J Invest Dermatol*. 2018;138(4):957–67.
- Thomas AC, Zeng Z, Rivière J-B, O’Shaughnessy R, Al-Olabi L, St-Onge J, et al. Mosaic Activating Mutations in *GNA11* and *GNAQ* Are Associated with Phacomatosis Pigmentovascularis and Extensive Dermal Melanocytosis. *J Invest Dermatol*. 2016;136(4):770–8.
- Vahidnezhad H, Youssefian L, Uitto J. Klippel-Trenaunay syndrome belongs to the PIK3CA-related overgrowth spectrum (PROS). *Exp Dermatol*. 2016;25(1):17–9.

Legends to figures.

Figure 1. Cutaneous vascular or pigmentary phenotypes associated with *GNAQ* and *GNA11*

mutations. (a) Patient 3886. Naevus vascularis mixtus (naevus flammeus and naevus anemicus; *GNAQ* p.Arg183Gly). (b) Patient 4396. PPV cesioflammea and naevus anemicus, macrocephaly, and SWS (*GNAQ* p.Arg183Gln). (c) Patient 1085. Naevus vascularis mixtus (naevus anemicus and cutis marmorata; *GNA11* p.Gln209His) (d) Patient 4037. PPV cesiomarmorata and naevus anemicus (*GNA11* p.Arg183Cys). (e) Patient 2846. Naevus vascularis mixtus (naevus roseus and naevus anemicus; *GNA11* p.Arg183Cys). (f) Patient 2824. Naevus flammeus and ipsilateral limb overgrowth. (*GNAQ* p.Arg183Gln-). (g) Patient 4849. Naevus flammeus, overgrowth (length and girth) and varicose veins (*GNAQ* p.Arg183Gln). (h) Patient 2579 Naevus vascularis mixtus (naevus anemicus and cutis marmorata) with ipsilateral lower limb hypotrophy (*GNA11* p.Arg183His). Patients or their parents consented to the publication of their image.

Figure 2. Distribution of clinical findings with respect to GNAQ and GNA11 mutations.

(A) Types of capillary malformations. (B) Pigmentary features and PPV types. (C) Associations with facial capillary malformations. (D) Associations with extra-cephalic capillary malformations. PPV: phacomatosis pigmentovascularis ; CALMs: café-au-lait macules ; SM: scleral melanocytosis; EDM: extensive dermal melanocytosis ; CM : capillary malformation ; MRI: magnetic resonance imaging.



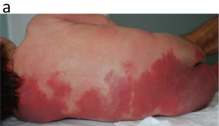

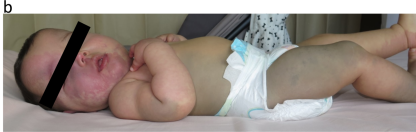

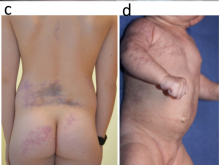

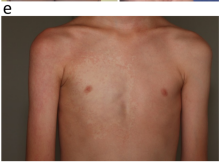

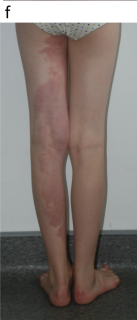

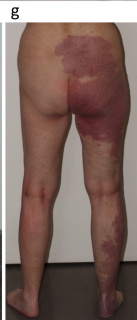

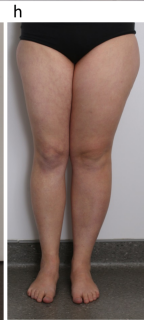

a**Capillary malformations**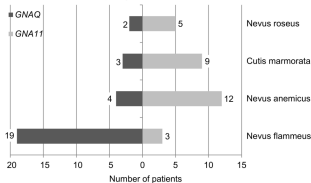 **b****Pigmentary features**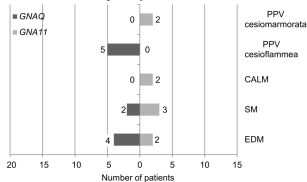 **c****Associations with facial CM**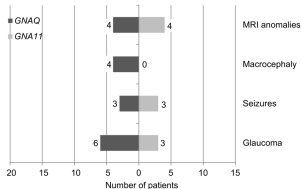 **d****Associations with extra-cephalic CM**